# **Cardiovascular Ultrasound**



Case report Open Access

# Should right ventricle dilatation during exercise have clinical implications in patients with chronic thromboembolic pulmonary hypertension? Case report

Carlos Cotrim\*<sup>1,2</sup>, Maria J Loureiro<sup>1,2</sup>, Rita Miranda<sup>1</sup>, Sofia Almeida<sup>1</sup>, Ana R Almeida<sup>1</sup>, Otília Simões<sup>1,2</sup>, Pedro Cordeiro<sup>1,2</sup> and Manuel Carrageta<sup>1,2</sup>

Address: <sup>1</sup>Cardiology Department, Garcia de Orta Hospital, Almada, Portugal and <sup>2</sup>Heart Failure and Pulmonary Hypertension Unit, Garcia de Orta Hospital, Almada, Portugal

Email: Carlos Cotrim\* - carlosadcotrim@hotmail.com; Maria J Loureiro - loureiro.mj@netcabo.pt; Rita Miranda - ritasmiranda@gmail.com; Sofia Almeida - sofia\_almeida@netcabo.pt; Ana R Almeida - anaalmeida@portugalmail.pt; Otília Simões - otiliafsimoes@gmail.com; Pedro Cordeiro - pmcordeiro@hotmail.com; Manuel Carrageta - mcarrageta@mail.telepac.pt

\* Corresponding author

Published: 27 December 2007

Cardiovascular Ultrasound 2007, 5:50 doi:10.1186/1476-7120-5-50

Received: 27 November 2007 Accepted: 27 December 2007

This article is available from: http://www.cardiovascularultrasound.com/content/5/1/50

© 2007 Cotrim et al; licensee BioMed Central Ltd.

This is an Open Access article distributed under the terms of the Creative Commons Attribution License (<a href="http://creativecommons.org/licenses/by/2.0">http://creativecommons.org/licenses/by/2.0</a>), which permits unrestricted use, distribution, and reproduction in any medium, provided the original work is properly cited.

#### **Abstract**

We describe the case of a 30-year-old female patient with chronic thromboembolic pulmonary hypertension that has an excellent functional capacity under treatment with sildenafil. She did an exercise stress echocardiography that revealed marked right ventricular dilatation during exercise. This information was used for clinical decision and the authors discuss the potential utility of this echocardiographyc sign.

#### **Background**

Dilatation of right ventricle induced by exercise was first described by Ramanath et al. [1] in a patient suspected of acute coronary syndrome that after exercise echocardiography revealed right ventricular dilatation and conducted to the correct diagnosis of acute pulmonary thromboembolism. Another patient with chronic thromboembolic pulmonary disease and severe pulmonary arterial hypertension with good response to treatment with bosentan experienced the same phenomenon [2]. We now describe a third case that, in our opinion highlights the utility of exercise echocardiography in this clinical setting.

# **Case presentation**

We report the case of a 30-year-old female patient, with a previous history of chronic pulmonary thromboembolism (PTE) and pulmonary arterial hypertension. She had C and S Protein deficit diagnosed at the first episode of

PTE two years ago. She was referred to our Unit for study and treatment.

The distance attained on the six-minute walk test at the first appointment was 516 meters.

Following right heart catheterization that revealed right atrial pressure of 9 mmHg, mean pulmonary arterial pressure of 31 mmHg, cardiac output of 2,6 l/min, pulmonary wedge pressure of 8 mmHg and pulmonary vascular resistance of 704 dynes.s.cm<sup>-5</sup> we verified that there was absence of vasodilation to adenosine infusion. She started therapy with bosentan 62,5 mg twice daily. On third day of therapy the hepatic enzymes increased by more than ten times the normal value and bosentan was replaced by sildenafil 25 mg three times daily. This produced a good therapeutic response with clinical improvement, as shown by a 600 meter with the six-minute walk test and a

gradient between right ventricle and right atrium of 32 mmHg and a normal eccentricity index of left ventricle (Fig. 1 and Additional file 1).

We performed Doppler exercise echocardiography [3] using the modified Bruce protocol. Right ventricular dilatation was observed near the peak exercise with an increased pulmonary artery systolic pressure (from 32 to 69 mmHg + right atrial pressure) and an eccentricity index profoundly alterated (Fig. 2 and Additional file 2). The short axis view obtained 40 seconds after exercise was normal again (Fig. 3 and Additional file 3).

The marked changes observed during exercise echocardiography conducted to pulmonary angiography that showed significant alterations in the main branches of the pulmonary artery. The patient was referred to pulmonary endarterectomy.

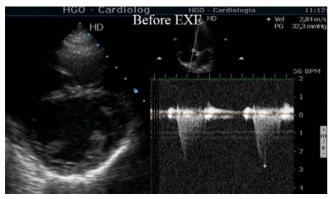

Figure I
Short axis view before exercise showing normal eccentricity index of left ventricle and normal pulmonary artery pressure.

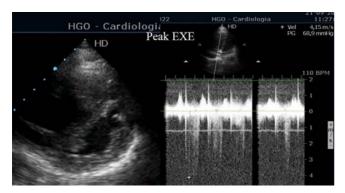

Figure 2
Short axis view at peak exercise showing alteration of eccentricity index of left ventricle, dilatation of right ventricle and severe pulmonary hypertension.

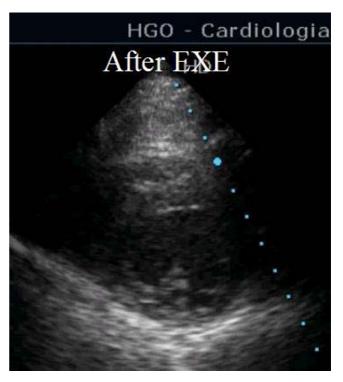

Figure 3
Short axis view shortly after exercise with normal dimensions and morphology of left and right ventricle.

## **Discussion and conclusion**

Treatment of pulmonary arterial hypertension secondary to chronic pulmonary thromboembolic disease is challenging and according to the established guidelines [4] for pulmonary thromboendarterectomy should be considered for patients with the following criteria: 1) NYHA functional class III or IV symptoms; 2) a preoperative pulmonary vascular resistance greater than 300 dynes.s.cm<sup>-5</sup>, or 800 dynes.s.cm<sup>-5</sup> according to other authors [5]; 3) surgical accessible thrombus (in main, lobar, or segmental pulmonary arteries), as determined by the appropriate studies; and 4) no severe comorbidities. In addition, some centres have suggested that mean PAP preoperatively should be at least ≥ 40 mmHg.

Our patient clearly doesn't fill the first criteria since under treatment [6] with sildenafil 25 mg three times daily she has an excellent 6 MWT of 600 meters. However she is young and complains of exertional dyspnoea. Besides exercise echocardiography disclose seriously impaired pulmonary vascular vasodilator reserve. We admit that, despite clinical benignity, the patient still had severely limited pulmonary vasodilator reserve and we performed pulmonary angiography.

In face of the result of the exercise echo we decided to refer the patient to a centre with experience in pulmonary endarterectomy. The presence or absence of this sign – right ventricular dilatation with exercise – should, in our opinion, be evaluated in patients with chronic pulmonary thromboembolic disease and pulmonary hypertension whenever there are uncertainties about the indication for surgical pulmonary endarterectomy. We think that this sign is probably ominous and should almost certainly reinforce the indication for surgery.

The acute morphologic changes in cardiac anatomy reflect the changes in right and left ventricular haemodynamics,. Echocardiography might be helpful in evaluating the acute hemodynamic response to pulmonary output increase that exercise elicits. The practical utility of this concept for clinical decision is demonstrated in this case report

#### **Authors' contributions**

CC performed exercise echocardiography, review literature and wrote the manuscript.

MJL, RM, SA, OS, PC are responsible for clinical assessment of the patient, participate in drafting, and revised the manuscript for important intellectual content.

ARA revised the manuscript for important intellectual content.

MC gave final approval to the manuscript.

All authors read and approved the final manuscript.

# Additional material

#### Additional file 1

Short axis view before exercise. Short axis view showing almost normal morphology of left and right ventricles

Click here for file

[http://www.biomedcentral.com/content/supplementary/1476-7120-5-50-S1.AVI]

#### Additional file 2

Short axis view at peak exercise. Short axis view showing marked dilatation of right ventricle and huge alteration of eccentricity of left ventricle. Click here for file

[http://www.biomedcentral.com/content/supplementary/1476-7120-5-50-S2.AVI]

#### Additional file 3

Short axis view shortly after exercise. Short axis view shortly after exercise showing normalization of cardiac morphology

Click here for file

[http://www.biomedcentral.com/content/supplementary/1476-7120-5-50-S3.AVI]

## **Acknowledgements**

Written informed consent was obtained for publication from the patient.

#### References

- Ramanath VS, Lacomis JM, Katz WE: Diagnosis of pulmonary embolism by acute right heart morphologic and hemodinamic changes observed during exercise stress echocardiography. J Am Soc Echocardiogra 2004, 17:1005-8.
   Cotrim C, Loureiro MJ, Miranda R, Lohmann C, Simões O, Cordeiro
- Cotrim C, Loureiro MJ, Miranda R, Lohmann C, Simões O, Cordeiro P, Fernandes R, Almeida S, Lopes L, Carrageta M: Right ventricle dilatation during exercise. A new sign? Rev Port Cardiol 2007, 26(9):939-940.
- 3. Cotrim C, Simões O, Loureiro MJ, Cordeiro P, Lopes L, Almeida S, lalá M, Miranda R, Carrageta M: Stress echocardiography in the evaluation of exercise physiology in patients with severe arterial pulmonary hypertension. New methodology. Rev Port Cardiol 2005, 24(12):1451-1460.
- Doyle RL, McCrory D, Channick RN, Simonneau G, Conte J: Surgical treatments/interventions for pulmonary arterial hypertension. ACCP Evidence-based clinical practice guidelines. Chest 2004, 126:63S-71S.
- Klepetko W, Mayer E, Sandoval J, trulock EP, Vachiery JL, Dartevelle P, Pepke-Zaba J, Jamieson SW, Lang I, Corris P: Interventional and Surgical Modalities of Treatment for Pulmonary Arterial Hypertension. J Am Coll Cardiol 2004, 43:73S-80S.
- Ghofrani H, Schermuly R, Rose F, Wiedemann R, Kohstall MG, Kreckel A, Olschewski H, Weissmann N, Enke B, Ghofrani S, Seeger W, Grimminger F: Sildenafil for long-term treatment of nonoperable chronic thromboembolic pulmonary hypertension. Am J Respir Care Med 2003, 167:1139-41.

Publish with **Bio Med Central** and every scientist can read your work free of charge

"BioMed Central will be the most significant development for disseminating the results of biomedical research in our lifetime."

Sir Paul Nurse, Cancer Research UK

Your research papers will be:

- available free of charge to the entire biomedical community
- peer reviewed and published immediately upon acceptance
- cited in PubMed and archived on PubMed Central
- yours you keep the copyright

Submit your manuscript here: http://www.biomedcentral.com/info/publishing\_adv.asp

